

Fig. 1

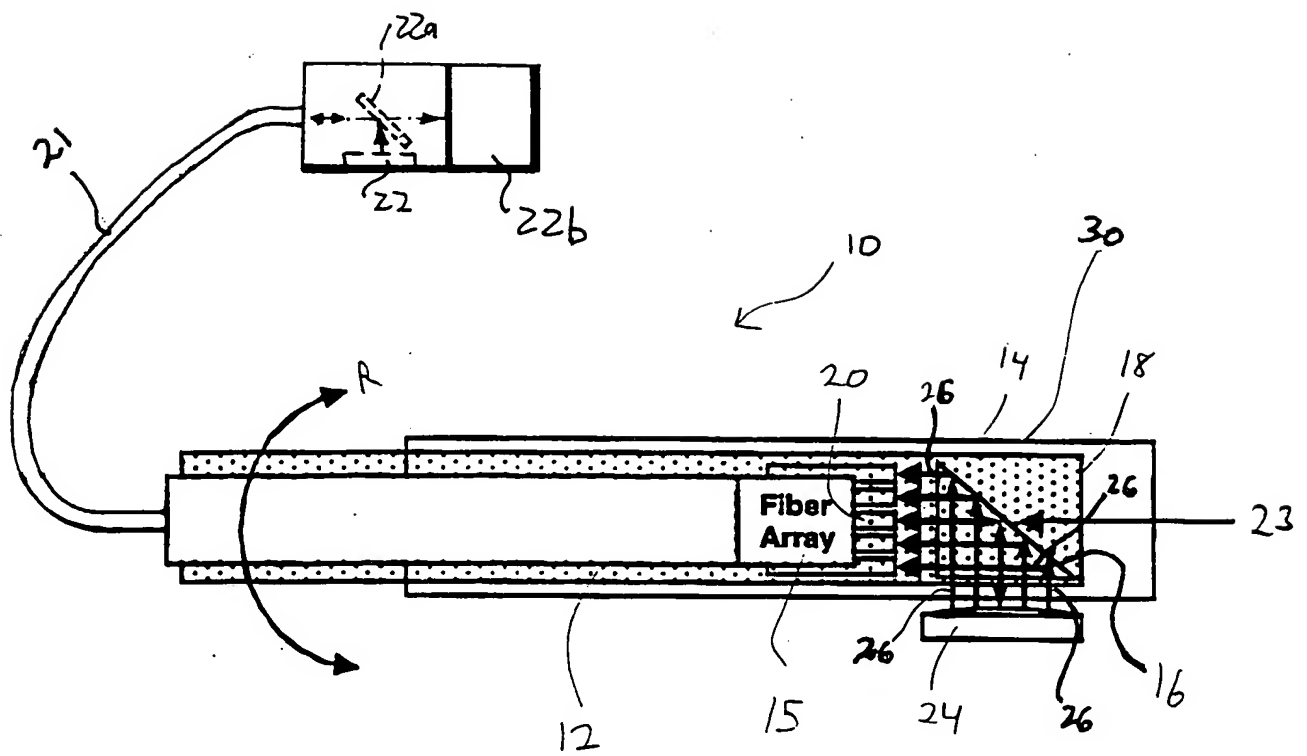

Fig. 2A

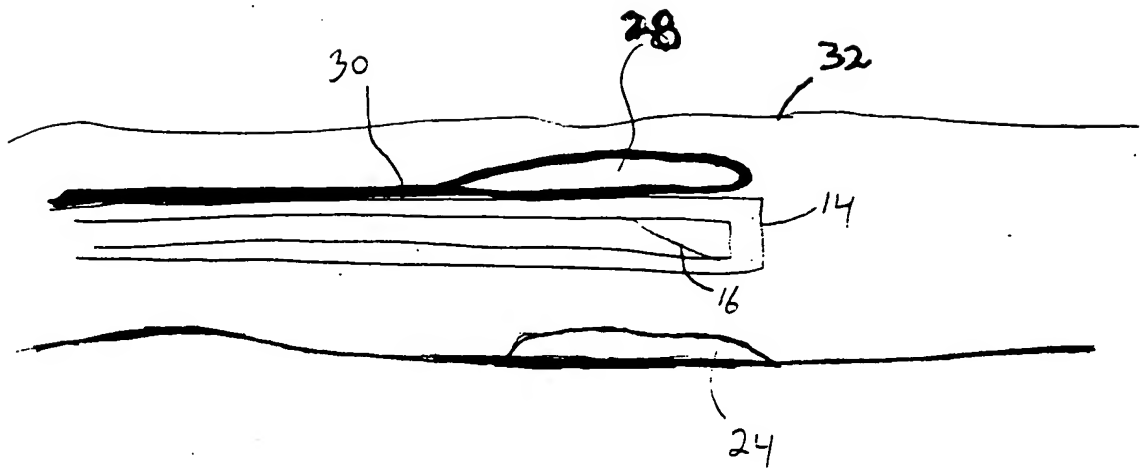

Fig. 2B

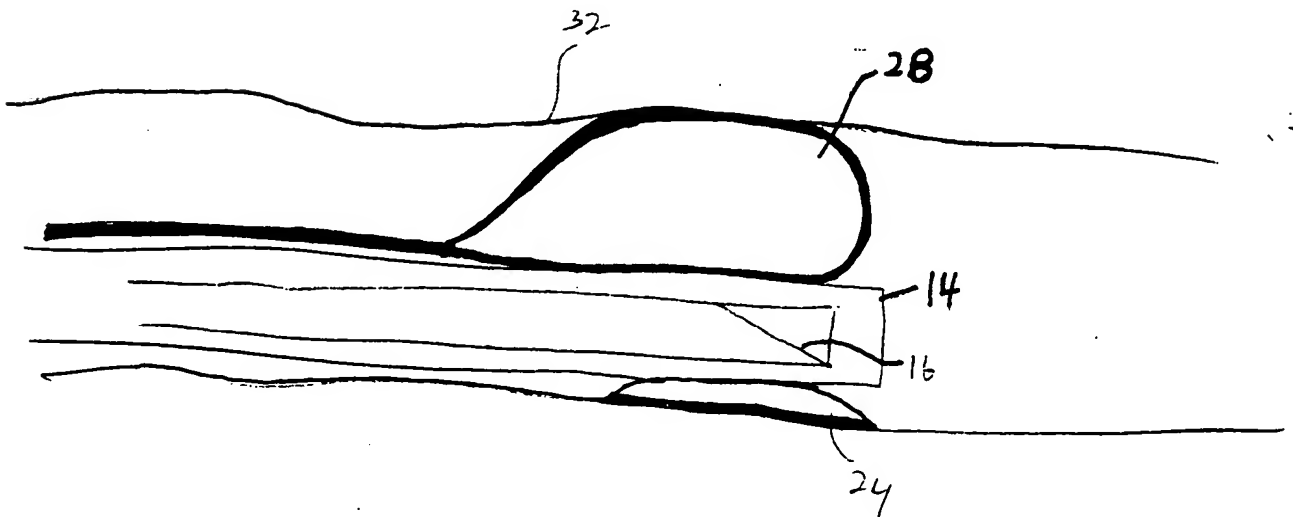

Figure 3

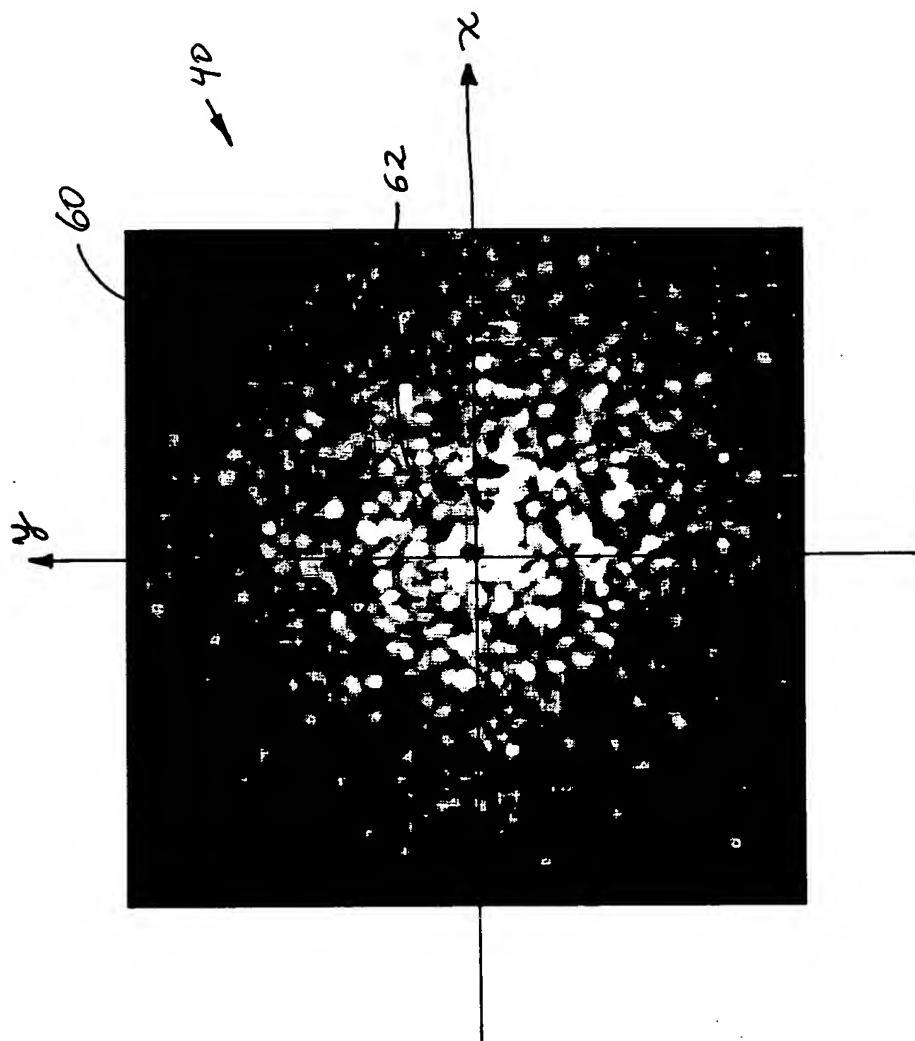

Fig. 4



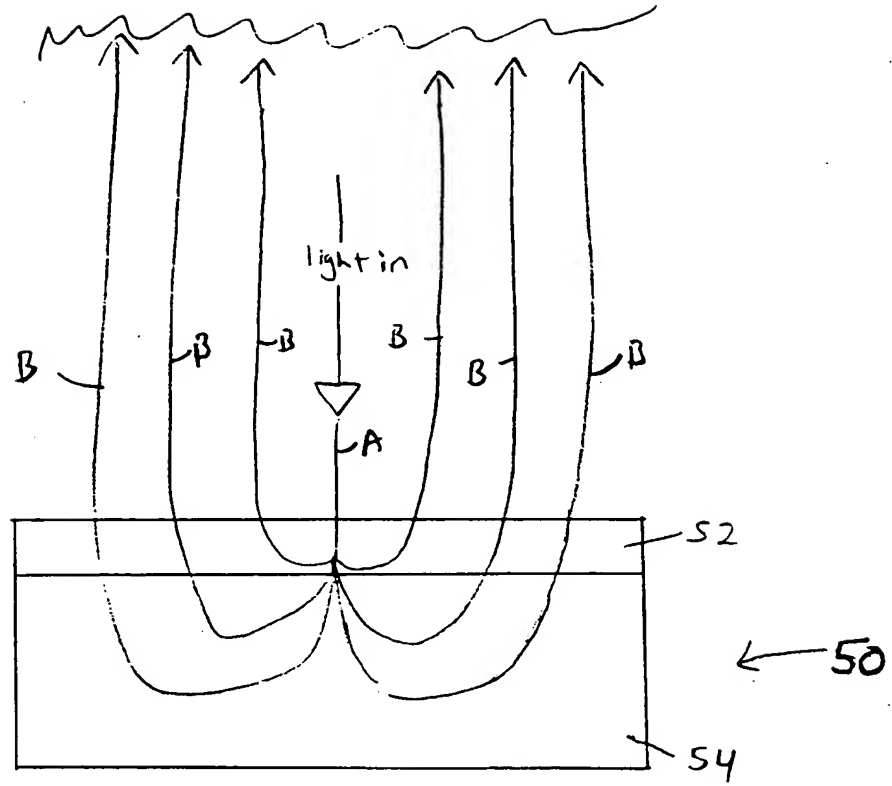

Lipid-rich plaque

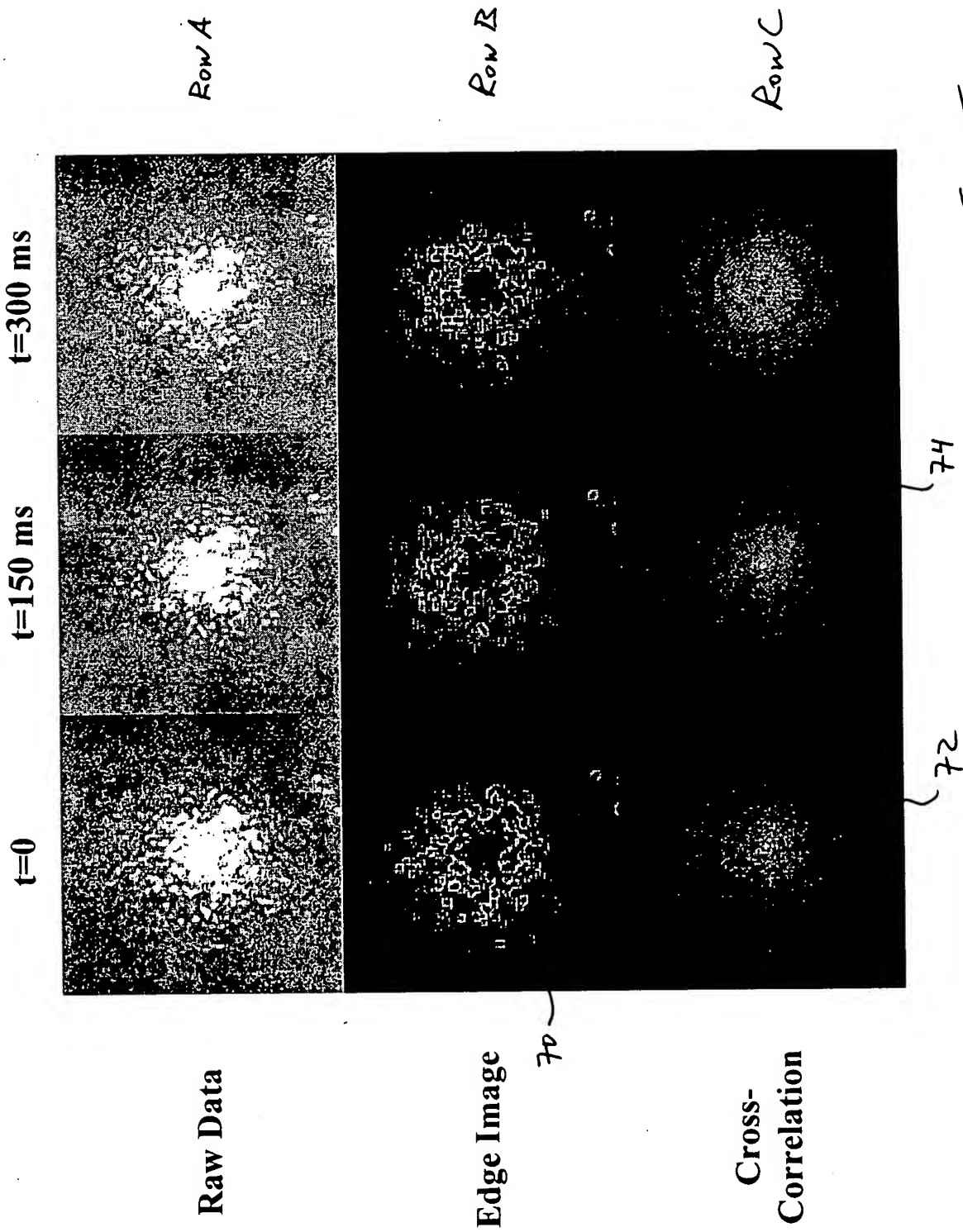

Fig. 5

Normal Aorta

Normal Aorta



Row A

Row B

Row C

Raw Data

Edge Image

Cross-
Correlation

Fig. 6

Figure 7

